VASUKULA LAXMI

06/09/2021 11:59:05

62 Years

Female

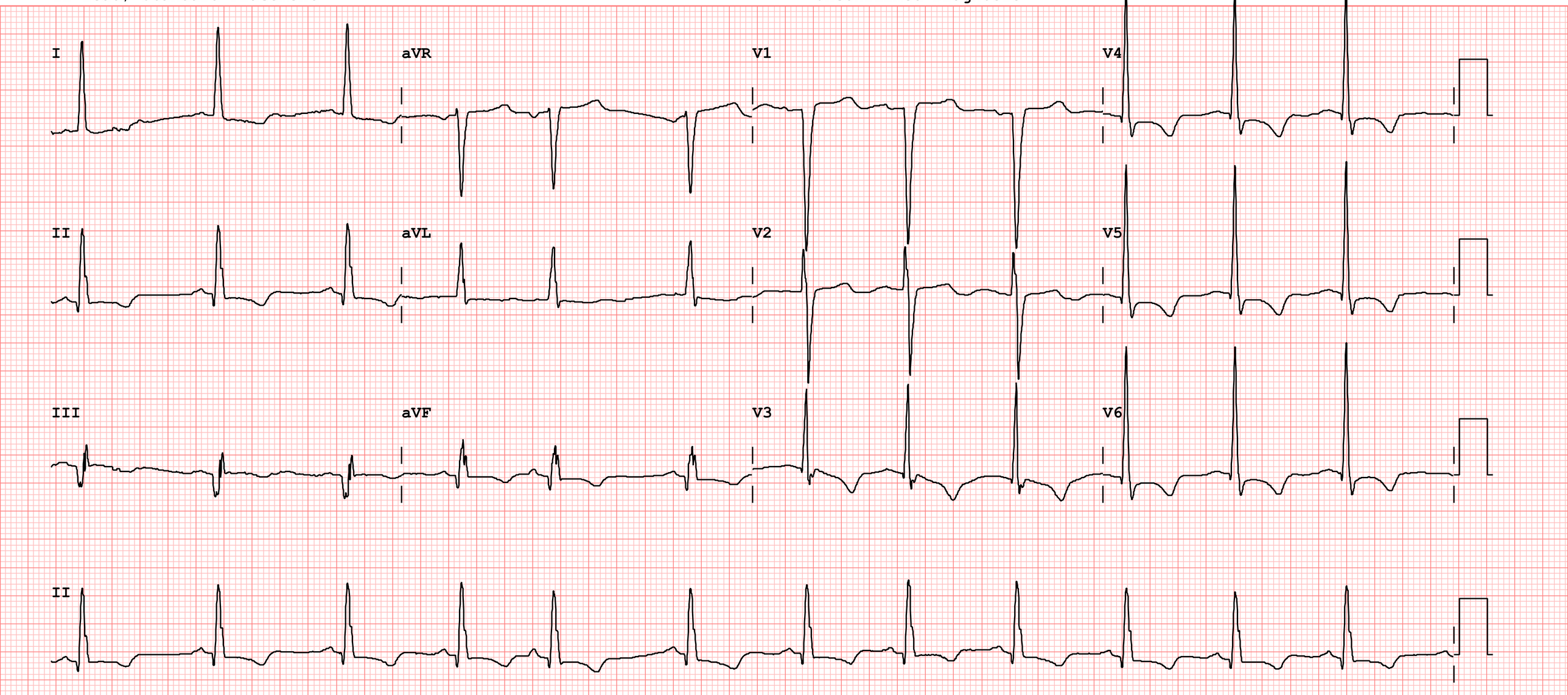
SRINIVASA HEART CENTRE,HNK,WGL.

Rate	74	. SINUS RHYTHM	normal P axis, V-rate 50- 99
RR	811	. ATRIAL PREMATURE COMPLEX	SV complex w/ short R-R interval
PR	149	. LVH WITH IVCD AND SECONDARY REPOL ABNRM	multi-criteria, wQRSd, abnr ST-T
QRSD	115	. INFERIOR INFARCT, AGE INDETERMINATE	Q>35mS, T neg, II III aVF
QT	457	. PROLONGED QT INTERVAL	QTc >500mS
QTcB	507		
QTcF	490		
--AXIS--			
P	55		
QRS	20		
T	216		

- ABNORMAL ECG -

12 Lead; Standard Placement

Unconfirmed Diagnosis



Device:

Speed: 25 mm/sec

Limb: 10 mm/mV

Chest: 10.0 mm/mV

F 60~ 0.15-150 Hz

100B CL

P?